

Content available at: <https://www.ipinnovative.com/open-access-journals>

IP International Journal of Ocular Oncology and Oculoplasty

Journal homepage: <https://ijooo.org/>

Original Research Article

Analysis of tumor protein p53 (p53) mutations in eyelid malignancy

Rajendra Prakash Maurya^{1,*}, Sanjay Kumar Bosak¹, Royana Singh²,
Virendra Pratap Singh¹, Samer Singh³, Per O Lundmark⁴, Shivangi Singh⁵,
Anil Kumar⁶, Tanmay Srivastav¹

¹Regional Institute of Ophthalmology, Institute of Medical Sciences, Banaras Hindu University, Varanasi, Uttar Pradesh, India²Dept. of Anatomy, Institute of Medical Sciences, Banaras Hindu University, Varanasi, Uttar Pradesh, India³Center of Experimental Medicine & Surgery, Institute of Medical Sciences, Banaras Hindu University, Varanasi, Uttar Pradesh, India⁴Dept. of Optometry, Radiography and Lighting Design, Faculty of Health and Life Sciences, University of South-Eastern Norway, Norway⁵Dept. of Ophthalmology, Himalayan Institute of Medical Sciences, Swami Rama Himalayan University, Dehradun, Uttarakhand, India⁶Dept. of Statistics, Faculty of Science and Technology, Mahatma Gandhi Kashi Vidyapeeth, Varanasi, Uttar Pradesh, India

ARTICLE INFO

Article history:

Received 05-08-2021

Accepted 10-10-2021

Available online 25-10-2021

Keywords:

p53protein

PCR

Eyelid tumor

Mutation

Polymorphism

Sequencing

Sebaceous gland carcinoma

Basal cell carcinoma

Squamous cell carcinoma

ABSTRACT

Purpose: The tumor protein p53 (or p53) gene plays a major role in the maintenance of normal cell growth and differentiation. Alteration in p53 gene is responsible for carcinogenesis. In this study, we evaluated the frequency of p53 mutation and clinicopathological findings in various eyelid malignancies.

Materials and Methods: We reviewed a cohort of 20 patients with various eyelid malignancies over one year. The expression of p53protein was analyzed by amplifying the exons 5-9 of p53 gene by conventional Polymerase Chain Reaction (PCR) followed by sequencing to identify mutations.

Results: The commonest eyelid malignancies was sebaceous gland carcinoma (SGC;50%) followed by basal cell carcinoma (BCC;45%) and squamous cell carcinoma(SCC; 5%). Study population/patients were mostly elderly (60 %, > 50 years of age) and female (75%). A total of 14 mutations were identified in the p53 genes in 9/20 (45%) patients at different intron or exon. Amongst them 6 patients (66.7%) had SGC and 3 (33.3%) had BCC. Out of the total 14 mutations identified, 8 intronic variation and 6 exonic mutations were identified. Out of 6 exonic variations, 5 caused frame shift mutations due to insertion or deletion of bases and one case was of substitution mutation (D281Y).

Conclusion: Sebaceous gland carcinoma (SGC) was found to be most prevalent eyelid cancer in the present study and it most frequent displayed mutation in the p53 genes among the all eyelid tumors investigated.

This is an Open Access (OA) journal, and articles are distributed under the terms of the [Creative Commons Attribution-NonCommercial-ShareAlike 4.0 License](https://creativecommons.org/licenses/by-nc-sa/4.0/), which allows others to remix, tweak, and build upon the work non-commercially, as long as appropriate credit is given and the new creations are licensed under the identical terms.

For reprints contact: reprint@ipinnovative.com

1. Introduction

Eyelid tumors are the most frequently observed in ophthalmic practices accounting for 5% of all skin tumors.¹ In the United State, Basal cell carcinoma (BCC) is the most common human eyelid cancer accounting for 90%

of eyelid tumors.^{2,3} Squamous cell carcinoma (SCC) is the second most common malignancy of eyelid in Caucasians accounting for about 10 – 20% of malignant tumors and 5% of the eyelid tumors.⁴ Potentially, the sebaceous gland carcinoma(SGC) is more fatal eyelid malignancy accounting for only 1% in the United States. However, in Asia, the sebaceous gland carcinoma is the

* Corresponding author.

E-mail address: mauryarp_bhu@yahoo.com (R. P. Maurya).

most common malignant eyelid tumor representing about 25 – 40% of all malignant eyelid tumors.^{5–7} Malignant melanoma is encountered rarely representing 1% of all eyelid malignancy but contributes a much higher proportion of death.⁸ Several studies have been investigated the relationship between the Muir-Torre Syndrome (MTS) and SGC. The Muir-Torre Syndrome (MTS), is an autosomal dominant condition with an association with cutaneous sebaceous neoplasia and internal visceral malignancies (colonic adenocarcinoma).^{9,10}

It is a well-known fact that the carcinogenesis starts with the genetic alteration (mutation) in either one of the genes, which are the proto-oncogene, DNA repair genes, and tumor suppressor genes. The tumor protein p53(p53) is a well-known tumor suppressor gene and has been associated with a variety of cancers.^{11–13} Human p53 is a highly conserved parallel exon gene that is located on the short arm of chromosome 17, which is about 20 kb in size.¹⁴ The gene was first discovered in 1979.¹⁵ The p53gene is regarded as the guardian of the genome (master regulator and transcription factor), normally kept at low levels in healthy cell but activated by oxidative stress and DNA damage. The p53inducesapoptosis when DNA damage occurs but may lead to the uncontrolled proliferation of cell and genetic instability when it fails. The p53 mutations in SGC, as suggested by its over expression indicate it to have a possible key role in UV radiation exposure and subsequent signal alterations.¹⁶ The Muir-Torre Syndrome has a defect in the DNA mismatch repair (MMR) gene. In MTS, the most commonly MSH2 and less frequently MLH1 DNA mismatch repair proteins are affected.¹⁶ Several mutations and nuclear expression of p53have been reported by different authors in primary malignant tumors.^{17–20} However, very few reports have highlighted the role of p53 mutations in eyelid carcinoma.

The present study aimed to determine the frequency of p53 gene mutation in various eyelid carcinomas and to investigate its clinicopathological correlations and prognostic significances in a clinical population comprised of North Indian region.

2. Materials and Methods

This cross-sectional hospital-based study was conducted over one year (from July2016-June 2017) in the Department of Ophthalmology and Department of Anatomy, Institute of Medical Sciences (IMS), Banaras Hindu University (BHU), Varanasi, India. The study was conducted following the declaration of the Helsinki principle and approved by the ethical committee of the Institute of Medical Sciences, Banaras Hindu University. All the patients were enrolled after getting the informed written consent. The samples were collected from patients with various eyelid carcinoma with selected according to inclusion and exclusion criteria. Twenty newly diagnosed and histologically confirmed

patients with primary eyelid carcinoma without earlier exposure to chemotherapy or radiotherapy were included in the present study. The detailed clinic-radiological findings of all patients were recorded. Tissue samples were taken either by incisional or excisional biopsy. The Haematoxylin and eosin-stained sections were examined to confirm the pathological diagnosis and to find out histopathological differentiation. Fine needle aspiration cytology was done from metastatic lymph node whenever present. The TNM staging was done according to the guidelines of the American Joint Committee on Cancer Classification System (AJCCCS).²¹

2.1. Blood sampling and DNA isolation

Three to five-milliliter peripheral venous blood was collected under aseptic precaution from all patients in EDTA-coated vials through venipuncture of antecubital vein. DNA isolation was done following a standard protocol and dissolved in tris-EDTA (TE) buffer. It was followed by measurement of DNA concentration by Nano drop spectrophotometer (Thermo Fisher Scientific, USA)and storage at -20°C till required.

2.2. Mutational analysis and sequencing

Mutation analysis of p53gene of patients (samples)was carried out by amplifying target regions, i.e, exons 5-9 and the intervening intronic using Polymerase Chain Reaction (PCR) and screening of the mutationsby sequencing (Sanger sequencing platform BIGDYE X terminator™). Primers used for PCR amplification of target regions were designed using primer3 software version 0.4.0 (<http://frodo.wi.mit.edu/primer3>) for p53 gene axon 5-9 using the sequence from the NCBI gene The primers were used amplified by Thermocycler (Applied Bio-system). In silico PCR analysis and BLAST searches were performed using the UCSC Genome Bioinformatics website (<http://genome.ucsc.edu/>)

DNA sequencing was used to screen/verify the candidate gene in the relevant affected individuals. PCR products were first purified by using the EXSOOP protocol. Briefly, PCR amplified DNA fragments were subjected oagarose gel electrophoresis, purified and sequenced using Sanger DNA sequencing method employing BIGDYE X terminator™ dye, on automated sequencer (3130xL Genetic Analyzer, Applied Biosystem). Data analysis was performed by software, Finch TV viewer (<http://geospiza.com/ftvdlinfo.html>). The gene mutations were verified by sequencing of the complimentary genomic sequences.

The Chi-squared test for equal proportions and Fisher's exact probability test was used for categorical variables. P-value sat less than 0.05 were considered statistically significant. Statistical analysis in the present study was carried out by using the SPSS-19 package for Windows

(SPSS Inc. Chicago, IL, USA).

3. Results

In the present study, a cohort of 20 patients, who had reported (IMS, BHU) with various types of eyelid carcinomas were enrolled. Out of these, 25% were male and 75% were of females in the age group of 31-80 years (median 70 years). The maximum case occurrences were noticed in the age group of 61-70 years (8/20; 40%). The frequency of eye-lid carcinoma tended to increase with age. The majority of patients belonged to lower socioeconomic status (65%) and rural background (75%). All patients had unilateral involvement - about 40% had right eye involvement while about 60% had left eyelid carcinoma which is shown in Table 1.

Histopathological examinations showed distribution of sebaceous gland carcinoma to be the most prevalent (10/20; 50%) followed by basal cell carcinoma (9/20, 45%) and squamous cell carcinoma (1/20; 5%) (Figures 1 and 2). Surprisingly most of the SGC (40%) observed were in the upper eyelid while BCC (20%) were in the lower lid.



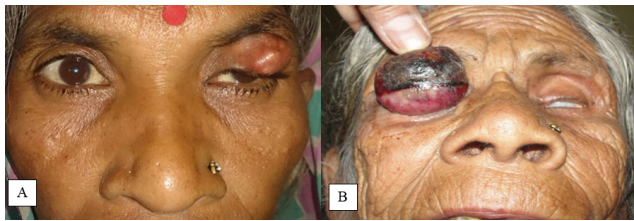

Fig. 1: Clinical photograph of (A) Middle aged female patient showing multi nodular Sebaceous Gland Carcinoma Left Upper eyelid. (B) One eyed old female patient having ulcero-nodular Squamous Cell Carcinoma of right eye upper lid.

PCR amplified exons 5-9 of the p53 gene were separated on 2% agarose gel (Figures 3 and 4) and sequenced. The multiple sequence alignment found no sequence variation in exon 5, 6 and 9 of the p53 gene. The G>T transversions were identified in the exons 7 and 8 of four out of 8 patients.

The study indicated that the p53 gene was frequently mutated (45%) in the total eyelid carcinomas observed in the test population. Analysis of the direct sequencing revealed a total of fourteen (14) mutations in different exons and introns of the p53 gene of 9 patients (45%). Here we have observed a total of 8 novel polymorphic intronic variations and 6 exonic variations dispersed in coding sequence of exons 7 and 8. Interestingly, in all cases evaluated, there was not a single case of genetic variation in exon 5, 6 and 9 of the p53 gene. To analyze the mutational status of p53 gene of patients displaying eyelid malignancies. Out of 6 exonic variation, 5 specimen displayed frameshift mutation due to insertion or deletion of amino acid (Tables 1 and 2 ins A, delGG, 2 ins C) and one was of substitution mutation (D281Y). Chromatograms displaying sequencing result for

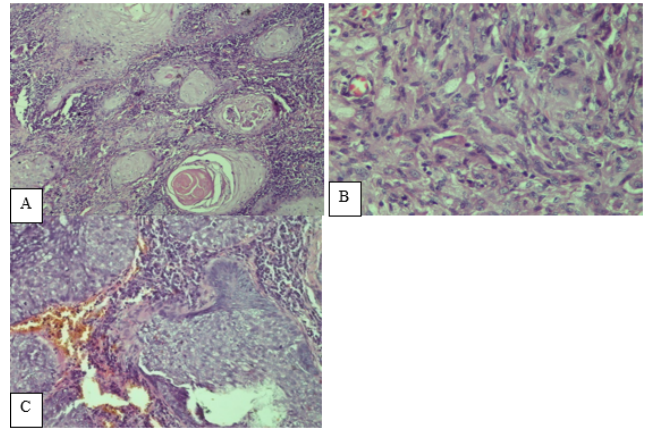

Fig. 2: Microphotograph of different histological section stained (Hematoxylin and Eosin x 100 X) showing (A) Squamous cell carcinoma showing keratin pearls, numerous malignant cells and mitotic figure. (B) Sebaceous gland carcinoma moderately differentiated showing lobules of malignant cells with sebaceous differentiation. (C) Basal cell carcinoma showing nests of pigment laden atypical basal cells with peripheral palisading & mitotic figures.

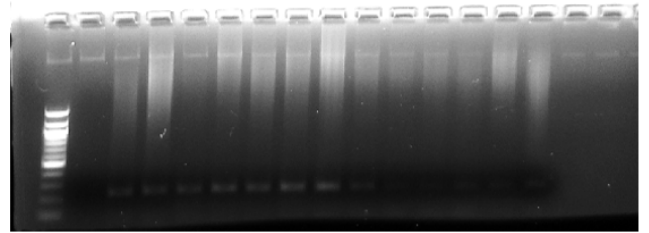

Fig. 3: PCR product of exon 5 and 6 in agarose gel viewed through ultraviolet light.

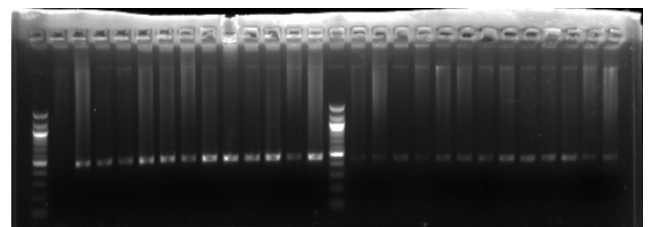

Fig. 4: PCR product of exon 7, 8 and 9 in agarose gel viewed through ultraviolet light.

mutation identified in exon 5, 6, 7, 8 and 9 are provided in Figures 5, 6, 7, 8 and 9. Further, we have concluded under 9 patients 6 (66.7%) patients having SGC and 3 (33.3%) having BCC observed mutation. No mutation was found in normal cases of various eyelid skin. The genetic variation of different patients is presented in Table 2.

Table 1: Distribution of Clinicopathological Characteristics of study of the subject

Parameters		No (n=20)	%
Sex	Male	5.0	25.0
	Female	15.0	75.0
Age (Years)	31-40	2.0	10.0
	41-50	5.0	25.0
	51-60	4.0	20.0
	61-70	8.0	40.0
	>70	1.0	5.0
	Urban	1.0	5.0
Residence	Semi-urban	4.0	20.0
	Rural	15.0	75.0
Pathological Diagnosis	Basal Cell Carcinoma	9.0	45.0
	Sebaceous Gland Carcinoma	10.0	50.0
	Squamous Cell Carcinoma	1.0	5.0
Laterality	Right Eye	8.0	40.0
	Left Eye	12.0	60.0
	Upper lid	12.0	60.0
Anatomical Location	Lower lid	6.0	30.0
	Medial Canthus	1.0	5.0
	Lateral canthus	1.0	5.0

Table 2: Distribution of patients based on genetic variation

Genomic position	Exon	Patient ID	Pathological Diagnosis	Amino Acid Change	Database Status
13377C>A	Intronic Variation	BHU ID 10/17 BHU ID 75/17	BCC SGC	Intronic Variation	Novel Polymorphic Variant
13874A>G	Intronic Variation	BHU ID 09/17	SGC	Intronic Variation	Novel Polymorphic Variant
14082T>G	Intronic Variation	BHU ID 09/17 BHU ID 30/17	BCC SGC	Intronic Variation	Novel Polymorphic Variant
13430C>T	Intronic Variation	BHU ID 09/17 BHU ID 30/17	SGC SGC	Intronic Variation	rs12947788
13724_13725insC	Coding sequence	BHU ID 20/17	BCC	Frameshift Mutation	Novel Variant
13760G>T	Coding sequence	BHU ID 181/17	BCC	D281Y	HGMD ID CM076566
13856G>T	Intronic Variation	BHU ID 181/17	SGC	Intronic Variation	Novel Polymorphic Variant
13859G>C	Intronic Variation	BHU ID 181/17 BHU ID 141/17	SGC SGC	Intronic Variation	Novel Variant
13870G>T	Intronic Variation	BHU ID 181/17 BHU ID 141/17	SGC SGC	Intronic Variation	Novel Variant
13894G>T	Intronic Variation	BHU ID 75/17	SGC	Intronic Variation	Novel Variant
13713_13714insC	Coding sequence	BHU ID 20/17 BHU ID 181/17	SGC SGC	R267T frameshifts	HGMD ID CD004355
13702_13703insA	Coding sequence	BHU ID 141/17	SGC	G262R frameshift	Novel Variant
13703_13704delGG	Coding sequence	BHU ID 20/17	SGC	G262 frameshift	Novel Variant
13708_13709insA	Coding sequence	BHU ID 141/17	SGC	L264T frameshift	Novel Variant

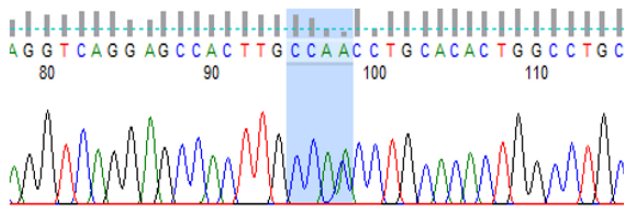

Fig. 5: Chromatogram show g.13377C >A variation in exon 7 of P53 gene

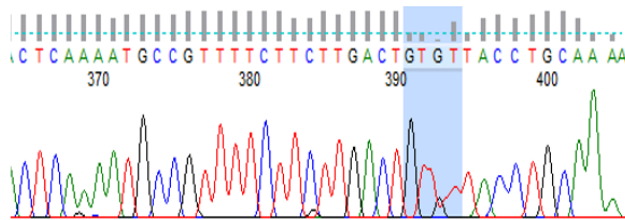

Fig. 6: Chromatogram show g.14082T>G variation in exon 7 of P53 gene

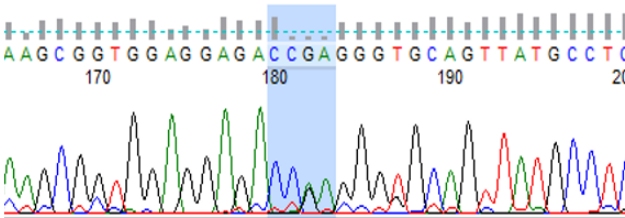

Fig. 7: Chromatogram show g.13874A>G variation in exon 8 of P53 gene

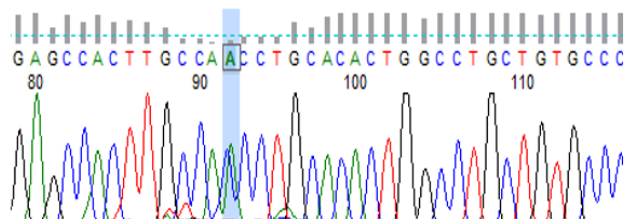

Fig. 8: Chromatogram show g.13377C >A variation in exon7 of P53 gene

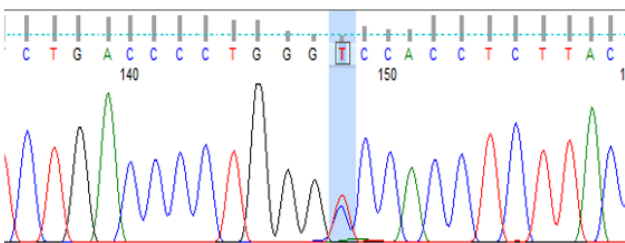

Fig. 9: Chromatogram show g.13430C>T variation in exon7 of P53 gene

4. Discussion

In present study we encountered three types of eyelid malignancies in patients, namely, SGC (10/20, 50%), BCC (9/20, 45%) and SCC (1/20, 5%). Our findings were consistent with a previously reported clinicopathological.² A study by Ramya et al had found sebaceous gland carcinoma (47.7%) to be the commonest malignant tumor of all, followed by BCC (26.8%) and SCC (21.9%).²² Almost similar finding was noted by Sihota et al; SGC (32.56%), BCC (29.77%) and SCC (28.08%) when they performed study over 313 Indian patients.²³ We have observed that most of the eyelid malignancies occurred in 6th-7th decades of life, predicting that with the advancement of age the chances of the occurrence of malignancies increase. This finding is in agreement with previously mentioned studies.²²⁻²⁴ Vitaliano and Urbach (1980),²⁴ who had also indicated age as an important risk factor in non-melanoma skin tumors. Gender wise females (75%) outnumbered males with females more likely to develop sebaceous eyelid tumors than males. We assume this may be the result of rural female being more exposed to smoke, dust, UV exposure, etc, in this part of India which could be predisposing them to more of these eyelid malignancies. This finding was in agreement with reported findings from a study by Shields JA.²⁵

The tumor protein p53(p53) is tumor suppressor genes located on chromosome 17 of humans is consider as a caretaker of genome. A high frequency of mutation in p53 has been implicated in the pathogenesis of various solid tumors.¹⁶ Current study observed a high prevalence of p53 gene is mutation in the majority of total eyelid carcinoma cases being reported (9/20, 45%). Previously, high prevalence of p53 gene mutations had been also reported in many carcinomas including those of ovary (47.8%), colorectum (43.2%), lung (38.6%), stomach (32.0%) and breast (25.1%) (<http://www.p53.iarc.fr>).²⁶⁻²⁸ However, in the development of cancers, the pathologic implication of p53 mutations has not been fully explored and established. In prostate and breast cancer, it is often observed that early detection of mutation is rare and tends to be more frequently detected at an advanced stage, suggesting mutation of p53 might occur at an advanced stage of tumor progression.²⁸ Out of the total 14 mutations identified in the current study, 8 were intronic variation, which is novel polymorphic variation. It is commonly present in the general population and does not produce disease. However, it may be speculated that in adverse conditions, it may be contributing to the disease condition. In two patient each of SGC and BCC, we found a common mutation of the p53 gene in the region (13430C>T) position cause disease in normal population which is often seen C–T transition on dipyrimidine or CC–TT mutations produced due to DNA lesion are generally result of UV exposure of skin are disease-causing mutation.

Interestingly, our study identified high prevalence of p53 mutation (6/9 SGC patients as compared to others, which are common in the Asian-Indian population. However, this is in contrast with several other studies that report more incidence of sebaceous gland carcinoma as compared to others mainly because of different geographical factors involved in the etiology of the p53 alteration in ocular SGC, which varied between 50–67%.²⁹ Kiyosaki et al dictated, based upon a small series of SGC cases, p53 gene (10/1567%) p53 mutation followed by Rb gene where 6/16 (37.5%) cases using next-generation sequencing technique (NGS). In the analyzed group of tumors two cases of SGC have been shown variation in exons 7 and 8 respectively at 13713_13714 insC genomic position cause disease associated with Li-Fraumeni syndrome that have been reported by others. Moreover, most of the mutations SGC and BCC but did not observed in SCC. However, the 1 should be noted as well e.g., which may be partially responsible for the observance of differential outcome with regard to prevalence of p53 mutation in our samples, e.g., limited number of samples absence of patients with melanoma and absence of p53 mutation in other mentioned eyelid carcinomas

5. Conclusion

Most of the tumors appeared in the latter part of life, i.e., 6th – 7th decades of life, mainly to those who work in the exposed area. Our mutation profiling shows that aberrant p53 could play a major role in various eyelid malignancies in which the sebaceous gland carcinoma could selectively be one of the preferred targets of p53 mutation. Our results indicate that in various eyelid malignancies p53 gene could be taken as a prognostic biomarker. Studies with a greater number of samples to validate the p53 mutations and its correlation with the clinicopathological condition/outcomes of various eyelid carcinoma are warranted. Followings are key message:

The alterations in Tumor Protein p53 (TP53 or p53), a key tumor suppressor protein involved in the maintenance of normal cell growth and differentiation, are frequently observed in different cancers (5–50%) including the eyelid cancers.

In the North Indian study cohort, eyelid malignancies were more prevalent in elderly (>50 years) females (75%) with sebaceous gland carcinoma (SGC) being the most frequent (50%), followed by the basal cell carcinoma (BCC; 45%) and the squamous cell carcinoma (SCC; 5%).

45% of the eyelid carcinomas (9/20) harbored mutation(s) in the p53 gene (8 intronic + 6 exonic; 11 novels), with SGCs comprising 2/3 cases (66.7%) and BCCs comprising about 1/3 (33.3%) cases, indicating the prominent role of p53 mutations in eyelid carcinomas esp. SGC.

6. Author Contributions

RPM, VPS, -designed the Study; SKB, RS -procured the samples and performed the experiments; VPS- provided critical input; AK-designed and performed the statistical analyses, RS-interpreted the results; RPM, VPS, SS-wrote the first draft of the manuscript with inputs from all co-authors; POL - critical appraisal of the manuscript; All authors reviewed and approved the final version of the manuscript prior to submission.

7. Conflict of Interest

The authors declare no potential conflicts of interest.

8. Funding support

No funding was received for this study.

References

1. Jr BC, Bartley GB. Treatment options and future prospects for the management of eyelid malignancies: An evidence-based update. *Ophthalmology*. 2001;108(11):2088–92. doi:10.1016/s0161-6420(01)00796-5.
2. Rathod A, Pandharpurkar M, Toopallik K, Bele S. A clinicopathological study of eyelid tumors and its management at a tertiary eye care center of Southern India. *MRIMS J Health Sci*. 2015;3(1):54–8.
3. P G. How crucial is its role in cancer? *Int J Curr Pharm Res*. 2011;3(2):19–25.
4. Mehta M, Fay A. Squamous cell carcinoma of the eyelid and conjunctiva. *Int Ophthalmol Clin*. 2009;49(1):111–21. doi:10.1097/IIO.0b013e3181928fb9.
5. Maurya RP, Bhatia RP, Thakur V, Maurya O, Kumar M. A Clinicopathological study of meibomian gland carcinoma. *Ann Ophthalmol Glauco*. 1997;29(1):27–30.
6. Ghosh SK, Bandyopadhyay D, Gupta S, Chatterjee G, Ghosh A. Rapidly growing extraocular sebaceous carcinoma occurring during pregnancy: a case report. *Dermatol Online J*. 2008;14(8):8.
7. Maurya RP, Singh VP, Singh MK, Srivastava T, Dwivedi M. Ocular sebaceous gland carcinoma in northern India: Clinicopathological features and treatment outcome. *IP Int J Ocul Oncol Oculoplasty*. 2016;2(3):168–74.
8. Sanchez R, Ivan D, Esmaeli B. Eyelid and periorbital cutaneous malignant melanoma. *Int Ophthalmol Clin*. 2009;49(4):25–43. doi:10.1097/IIO.0b013e3181b7eea7.
9. Lachiewicz AM, Wilkinson TM, Groben P. Muir-Torre Syndrome. *Am J Clin Dermatol*. 2007;8(5):315–9.
10. Pettey AA, Walsh JS. Muir-Torre Syndrome: a case report and review of the literature. *Cutis*. 2005;75(3):149–55.
11. Benjamin CL, Ananthaswamy HN. p53 and pathogenesis of skin cancer. *Toxicol Appl Pharmacol*. 2007;224(3):241–8.
12. Kruse JP, Gu W. Modes of p53 regulation. *Cell*. 2009;137(4):609–22.
13. Hall PA, Mccluggage WG. Assessing p53 in clinical contexts: unlearned lesions and new perspectives. *J Pathol*. 2006;208(1):1–6. doi:10.1002/path.1913.
14. Lamb P, Crawford L. Characterization of the human p53 gene. *Mol Cell Biol*. 1986;6(5):1379–85. doi:10.1128/mcb.6.5.1379-1385.1986.
15. Chang C, Siammons DT, Martin MA, Mora PT. Identification and partial characterization of new antigens from simian virus 40-transformed mouse cells. *J Virol*. 1979;31(2):463–71.
16. Shalin SC, Sakharpe A, Lyles LD, Calonje E, Lazar A. p53 staining correlates with tumor type and location in Sebaceous neoplasm. *Am J Dermatopathol*. 2012;34(2):129–38. doi:10.1097/DAD.0b013e3181ed39f9.

17. Singh R, Maurya RP, Boshak S, Singh MK, Singh VP. Sebaceous gland carcinoma and its correlation with different signaling pathways with emphasis on p53. *Int J Ocular Oncol Oculoplasty*. 2016;2(1):11–8.
18. Bolshakov S, Walker CM, Strom SS. p53 mutations in human aggressive and nonaggressive basal and squamous cell carcinomas. *Clin Cancer Res*. 2003;9(1):228–34.
19. Gonzalez-Fernandez F, Kaltreider SA, Patnaik BD, Retief JD, Bao Y, Newman S, et al. Sebaceous carcinoma. Tumor progression through mutational inactivation of p53. *Ophthalmology*. 1998;105(3):497–506. doi:10.1016/S0161-6420(98)93034-2.
20. Kiyosaki K, Nakada C, Hijiya N. Analysis of p53 mutations and the expression of p53 and p21 WAF1/CIP1 protein in 15 cases of Sebaceous carcinoma of the eyelid. *Invest Ophthalmol Vis Sci*. 2010;51(1):7–11. doi:10.1167/iovs.09-4127.
21. Edge SB, Byrd DR, Compton CC. Carcinoma of the eyelid. In: *AJCC Cancer Staging Manual*. 7th Edn. vol. 2010. New York, NY: Springer; p. 523–30.
22. Ramya BS, Dayanand SB, Raghunatha AR. Tumors of eyelid- a histopathological study of 86 cases in a tertiary hospital. *Int J Sci Res Pub*. 2014;4:1–5.
23. Sihota R, Tandon K, Betharia SM, Arora R. Malignant eyelid tumors in an Indian population. *Arch Ophthalmol*. 1996;114(1):108–9. doi:10.1001/archophth.1996.01100130104031.
24. Vitaliano PP, Urbach F. The relative importance of risk factors in non-melanoma carcinoma. *Arch Dermatol*. 1980;116(4):454–6.
25. Shields JA, Demirci H, Marr BP, Eagle RC, Shields CL. Sebaceous carcinoma of the ocular region: a review. *Survey Ophthalmol*. 2005;50(2):103–22. doi:10.1016/j.survophthal.2004.12.008.
26. UCSC Genome Bioinformatics website (<http://genome.ucsc.edu/>);
27. Takahashi T, Nau MM, Chiba I, Birrer MJ, Rosenberg RK, Vinocour M, et al. p53: a frequent target for genetic abnormalities in lung cancer. *Science*. 1989;246(4929):491–4. doi:10.1126/science.2554494.
28. Davidoff AM, Kerns BJ, Iglehart JD, Marks JR. Maintenance of p53 alterations throughout breast cancer progression. *Cancer Res*. 1991;51(10):2605–10.
29. Kiyosaki K, Nakada C, Hijiya N, Tsukamoto Y, Matsuura K, Nakatsuka K, et al. Analysis of p53 mutations and the expression of p53 and p21WAF1/CIP1 protein in 15 cases of sebaceous carcinoma of the eyelid. *Invest Ophthalmol Vis Sci*. 2010;51:7–11. doi:10.1167/iovs.09-4127.

Author biography

Rajendra Prakash Maurya, Assistant Professor

Sanjay Kumar Bosak, Senior Resident

Royana Singh, Professor

Virendra Pratap Singh, Professor

Samer Singh, Assistant Professor

Per O Lundmark, Professor

Shivangi Singh, Senior Resident

Anil Kumar, Associate Professor

Tanmay Srivastav, Ex-Senior Resident

Cite this article: Maurya RP, Kumar Bosak S, Singh R, Singh VP, Singh S, Lundmark PO, Singh S, Kumar A, Srivastav T. Analysis of tumor protein p53 (p53) mutations in eyelid malignancy. *IP Int J Ocul Oncol Oculoplasty* 2021;7(3):243-249.